

Development of Jaws

Dr. Ume Hani

Dept. of Oral Biology

Development of Mandible

The mandible develops **intramembranously** from the first pharyngeal arch (mandibular arch) at **6th week**.

Meckel's cartilage extends from the cartilaginous otic capsule in the region of the developing ear to a midline symphysis.

Meckel's cartilage **ONLY** provides a framework for the developing mandible.



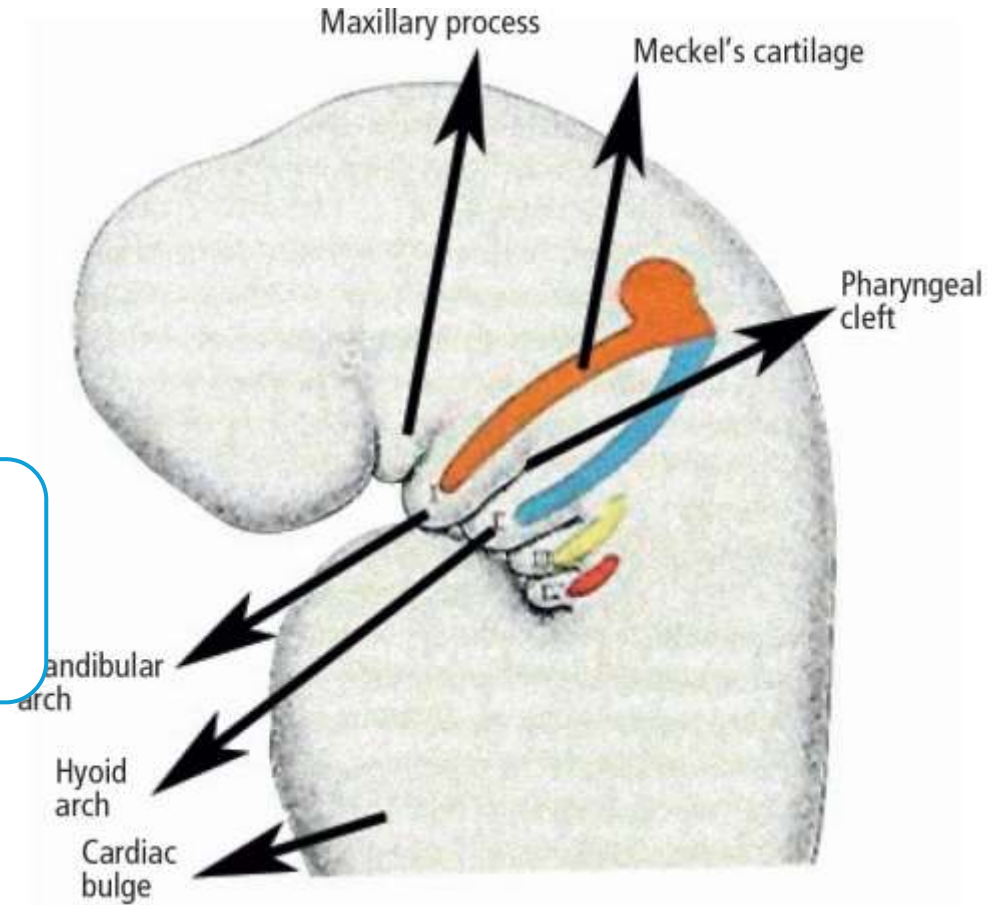

Development of Mandible

During the **7th week**, mesenchyme (anterolaterally) around Meckel's cartilage condenses to form fibrous tissue.

Centers of ossification appear in this fibrous tissue at a site close to the **future mental foramen**.



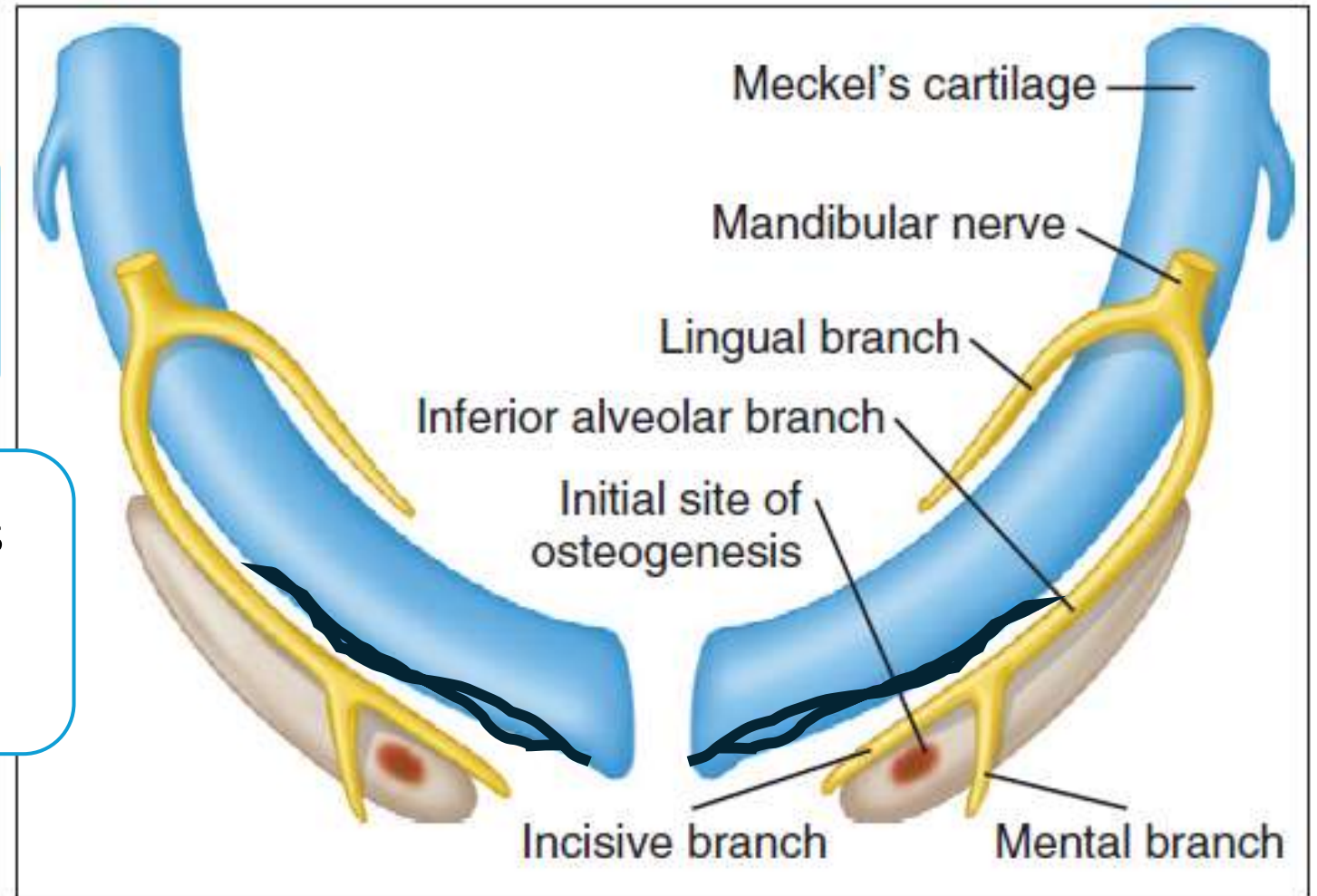

Development of Mandible

From this centre, bone formation spreads rapidly **backwards**, **forwards and upwards**, around the inferior alveolar, incisive and mental nerves

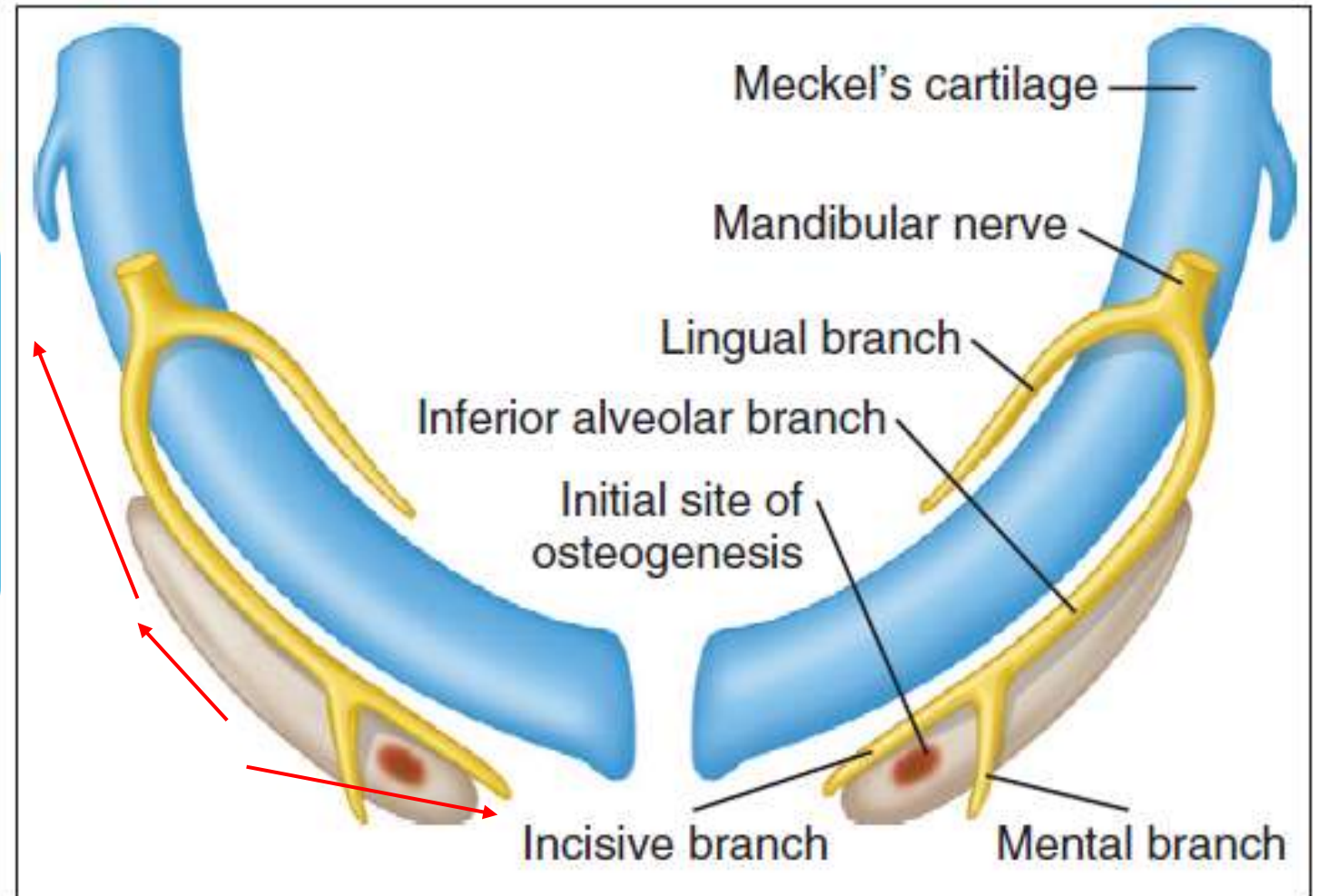

Development of Mandible

The ramus of the mandible develops by a rapid spread of ossification, posteriorly turning away from Meckel's cartilage.

Fate of Meckel's

- remnants anterior region of the mandibular symphysis until birth
- The dorsal part ossifies to form ear ossicles
- Perichondrium of Meckel's persists as the sphenomandibular and sphenomalleolar ligaments



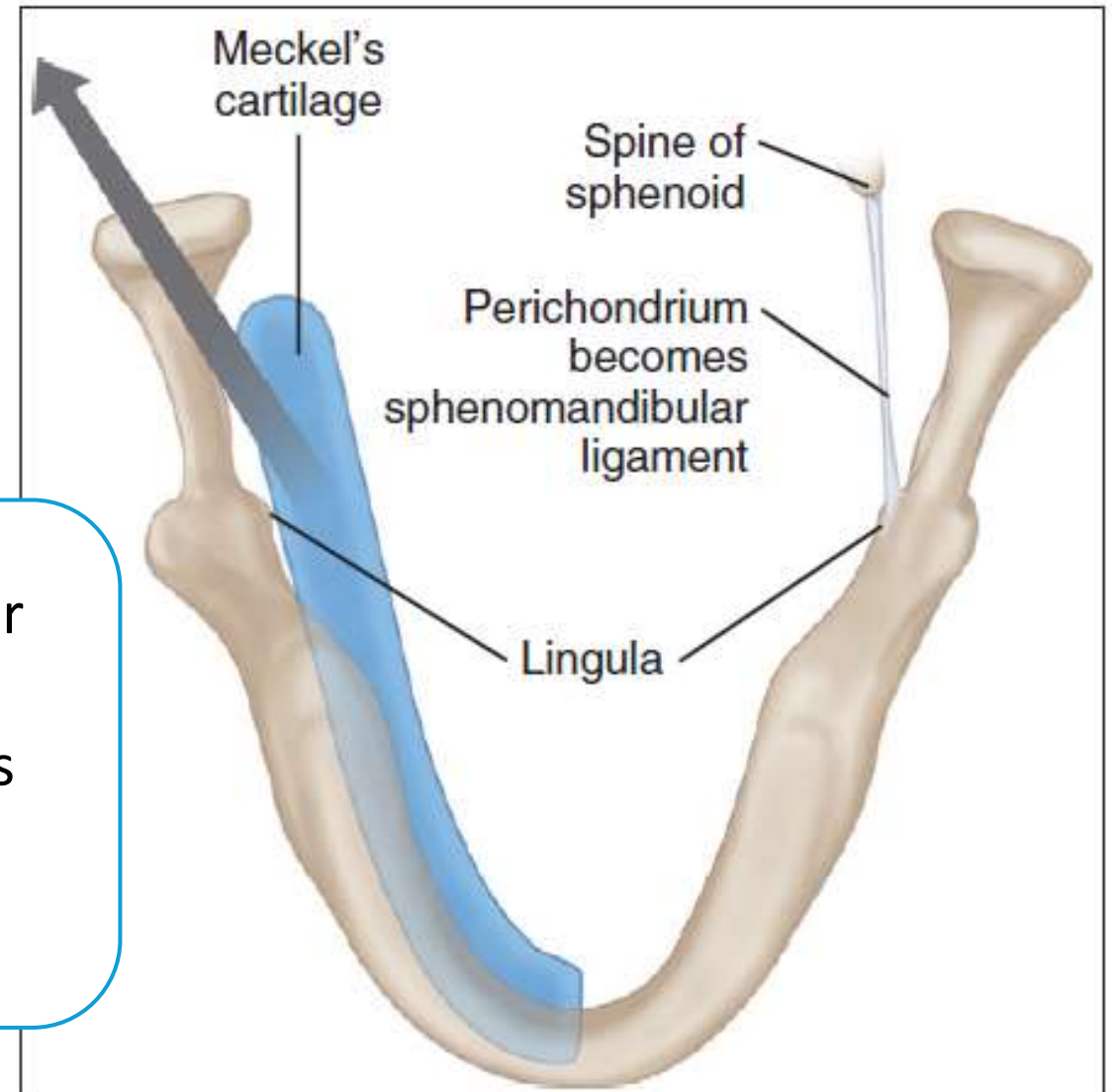

Development of Mandible

Endochondral ossification starts at 10-14th weeks when secondary cartilages develop

1. Condylar cartilage (growth center)
2. Coronoid cartilage
3. Symphyseal cartilage



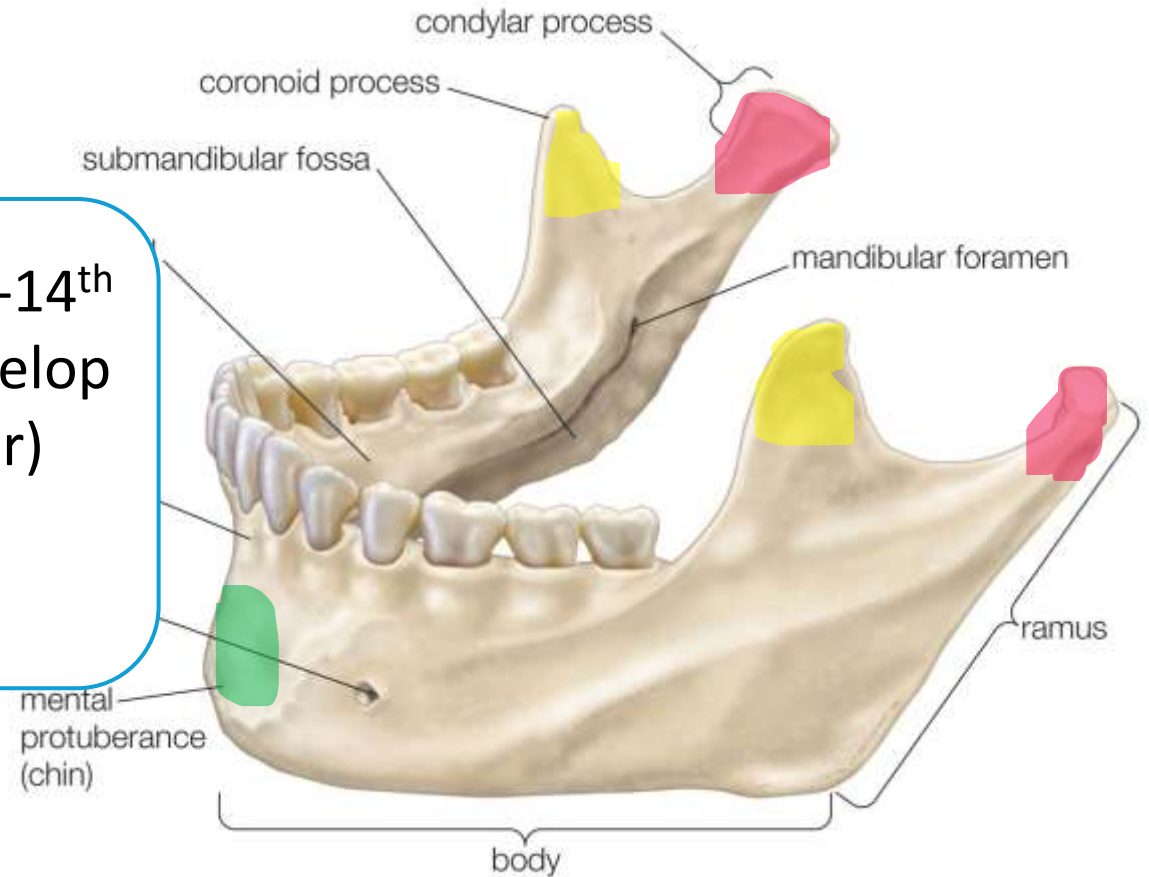

Growth of Mandible

1. Growth of alveolar processes
2. Continuous remodeling
3. Condylar growth center (forward and downward)

Growth of Mandible

+ Deposition

— Resorption

Height: Alveolar processes

Length: Ramus, condyle and coronoid

Width: Inner and outer surface of mandible



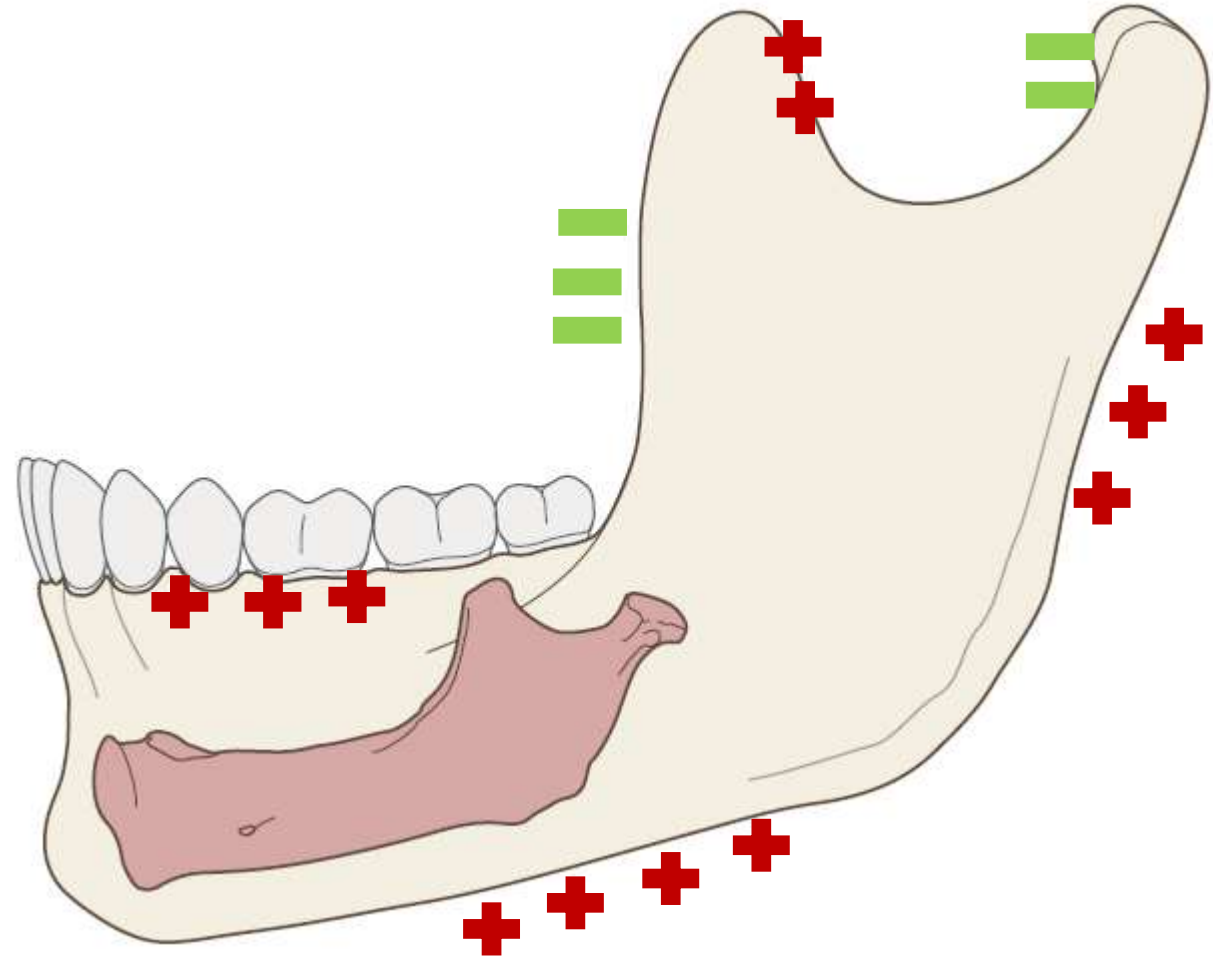

Development of Maxilla

The maxilla develops entirely by **intramembranous ossification** from the first pharyngeal arch.

Develops in the mesenchyme of the maxillary process of the arch (developing deciduous canine) at **8th week**.



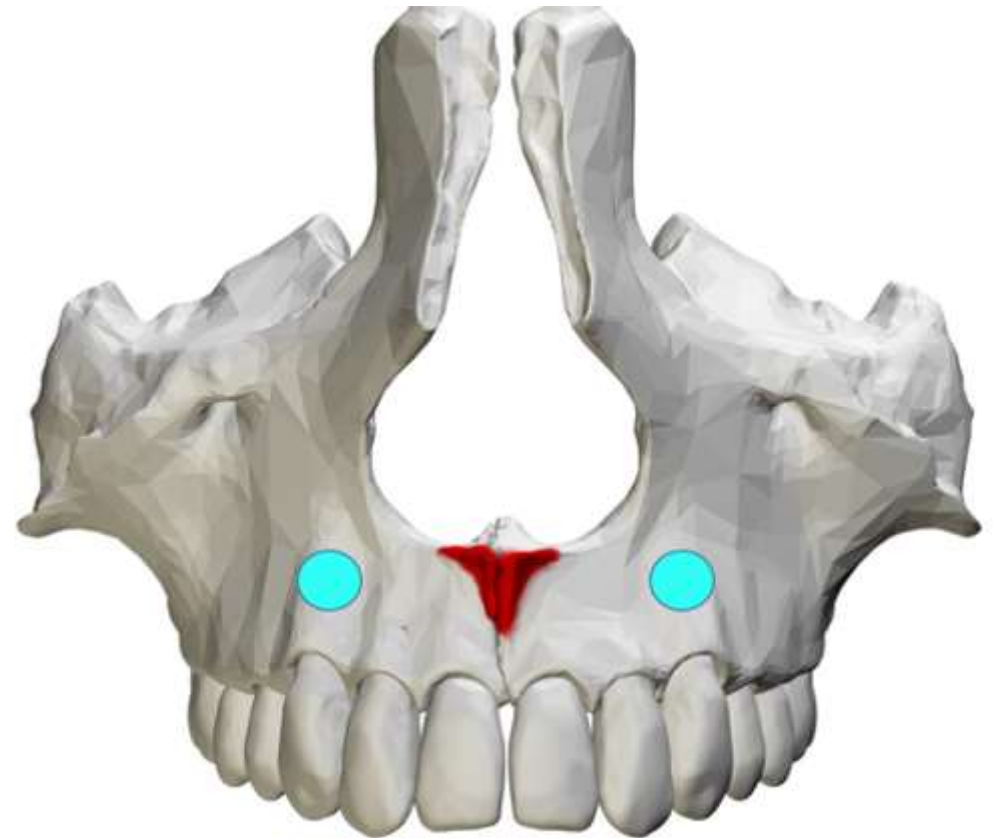

Development of Maxilla

Ossification spreads as follows

- Forward → forming the alveolar process (which will contain tooth sockets)
- Upward → forming the frontal process (toward the orbit)
- Backward → forming the zygomatic process (toward the cheekbone)
- Medially → forming the palatine process (toward the nasal septum) and palate



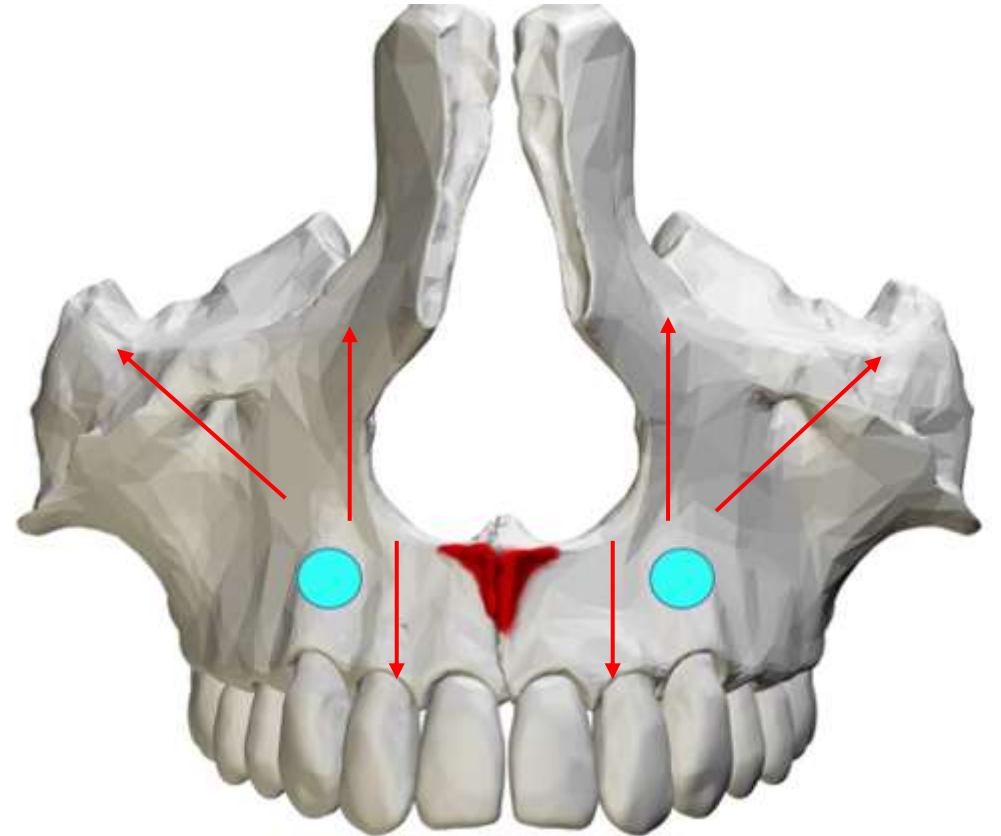

Growth of Maxilla

Alveolar process development
Sutural growth
Bone remodelling
Enlargement of maxillary sinus
Subperiosteal bone formation



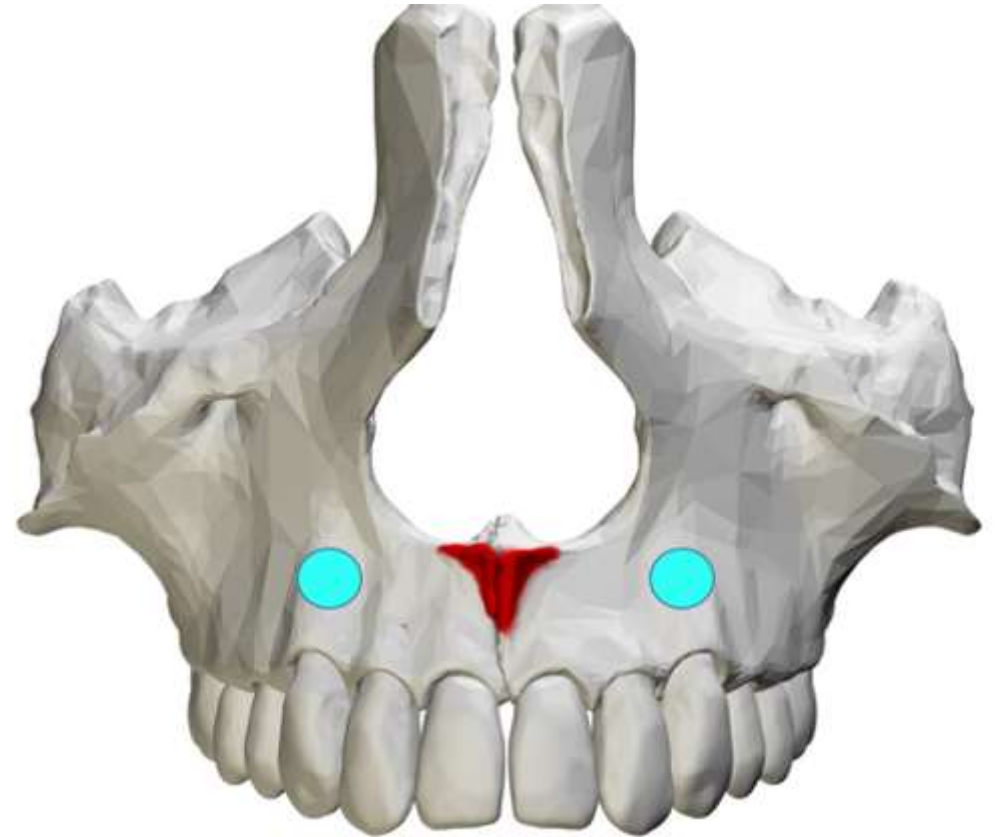

Growth of Maxilla

1. Sutural Growth: (median palatine, frontomaxillary, zygomaticomaxillary, nasomaxillary, etc.). New bone is deposited at these sutures. Pushes the maxilla **downward and forward**: increase in facial height

2. Alveolar Process Development: Growth of the alveolar process increases the **vertical height of the maxilla**.

3. Bone Resorption and Formation (Remodeling): Bone is deposited on the posterior surface of the maxilla. Bone is resorbed on some anterior surfaces.

4. Enlargement of the Maxillary Sinus

The maxillary sinus enlarges during growth by resorption of its walls: growth of the midface.

5. Subperiosteal Bone Formation

New bone is deposited beneath the periosteum. This increases the width and thickness of the maxilla.



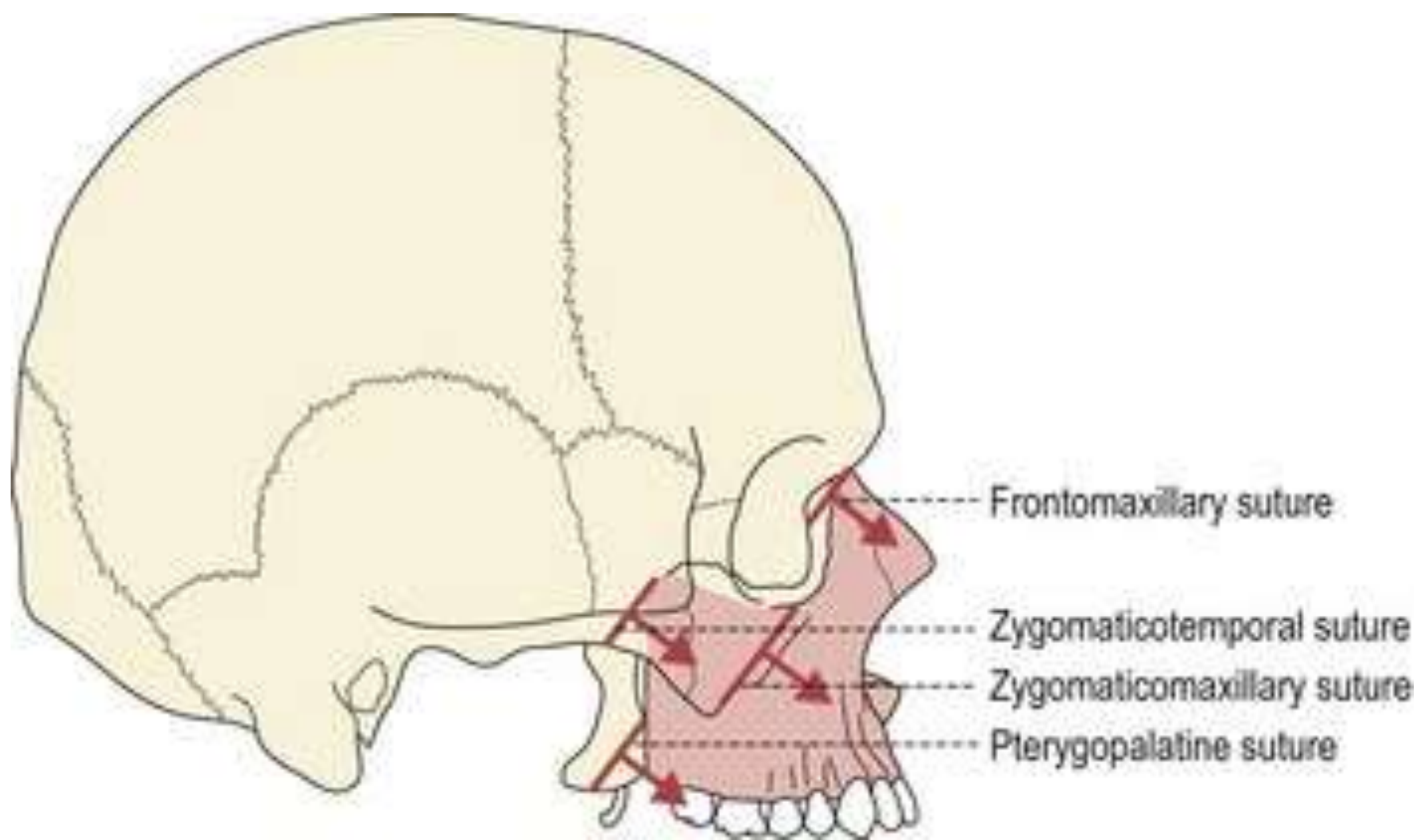

Growth of Maxilla

- The nasal septum is thought to pull the maxilla forward through a small ligament called the septo-premaxillary ligament
- The height of the maxilla increases mainly because of the growth of the alveolar process
- Width of the maxilla increases at the median palatine suture, with more widening at the back than at the front.



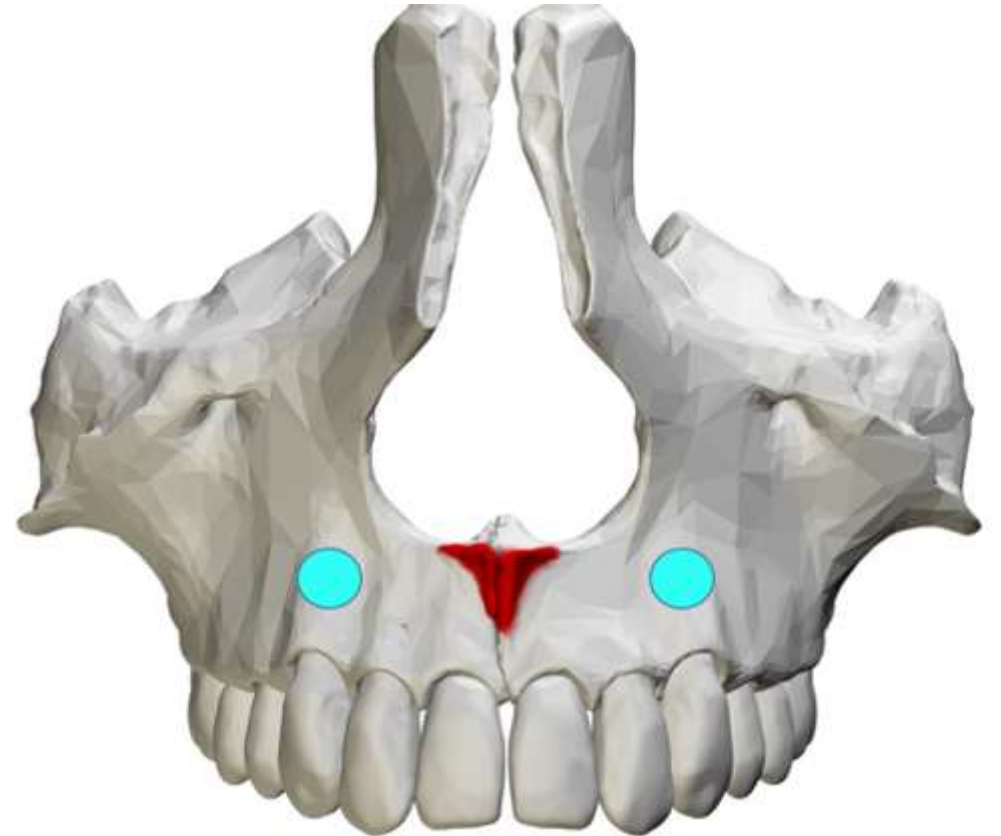

THANK YOU